Medical Image Open Access

## Changing the Shape of the Double-Pigtail Stent to Attenuate Urinary Stent's Symptoms

## Benoît Vogt\*, Arnaud Desgrippes and François-Noël Desfemmes

Department of Urology, Polyclinic of Blois, 1 Rue Robert Debré, 41260, The Chaussée Saint-Victor, France

\*Corresponding author: Benoît Vogt, Department of Urology, Polyclinic of Blois, 1 Rue Robert Debré, 41260, The Chaussée Saint-Victor, France, Tel: 33663220844; E-mail: message@benoitvogt.fr

Received date: Nov 26, 2014, Accepted date: Nov 27, 2014, Published date: Dec 02, 2014

Copyright: © 2014 Vogt B, et al. This is an open-access article distributed under the terms of the Creative Commons Attribution License, which permits unrestricted use, distribution, and reproduction in any medium, provided the original author and source are credited.

## **Medical Images**

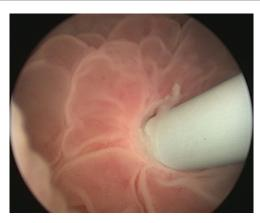

**Figure 1:** Appearance of the inflamed ureteral meatus around the double-pigtail stent.

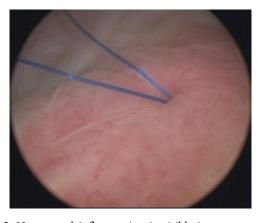

Figure 2: No ureteral inflammation is visible in contact with the suture thread.

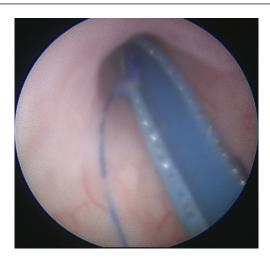

**Figure 3:** Appearance of the manually sculpted tail of the pigtail suture stent (endoscopic view).

## Description

These photographs show a ureteral meatus intubated with a double-pigtail stent or a thin thread.

The double-pigtail stent's inflammation may induce bladder symptoms and pain.

The replacement of the lower part of the stent by a thread improves tolerance.

Tolerance could be further improved by smoothing the transition between stent and thread.